PC

Panchavati Care Hospital
Multispeciality hospital · 24 x 7 emergency

Peth Road, Panchavati, Nashik 422003
Tel: +91 253 262 9000
ipd@panchavaticare.example

X-RAY CHEST PA VIEW

Patient Name	**: Mr. Harish Chandra Gupta**	Accession No.	: PC-XR-26-08734
Age / Sex	: 74 Y / Male	Modality	: Computed radiography (CR)
Patient ID	: GMS-10232	Study Date	: 20/08/2026
Referred By	: Dr. Ananya Rao	Reported	: 20/08/2026 01:30 PM

CLINICAL DETAILS

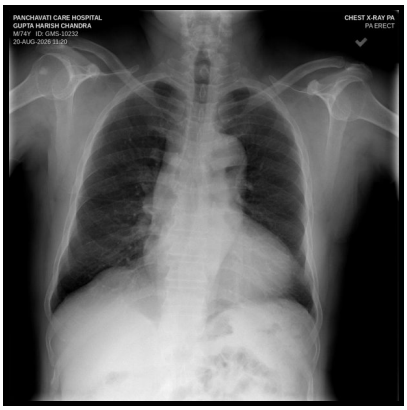
Breathlessness, orthopnoea, known AF and LV dysfunction.

FINDINGS

Cardiac silhouette is enlarged (CTR about 0.6). Upper lobe blood diversion. Mild prominence of the hila. Blunting of the right costophrenic angle — small effusion. No focal consolidation.

IMPRESSION

1. **Cardiomegaly with features of pulmonary venous hypertension.**
2. **Small right pleural effusion.**



Key image

Kindly correlate clinically. Not valid for medico-legal purposes.

Dr. Sanjay Wagh
MD (Radiology)